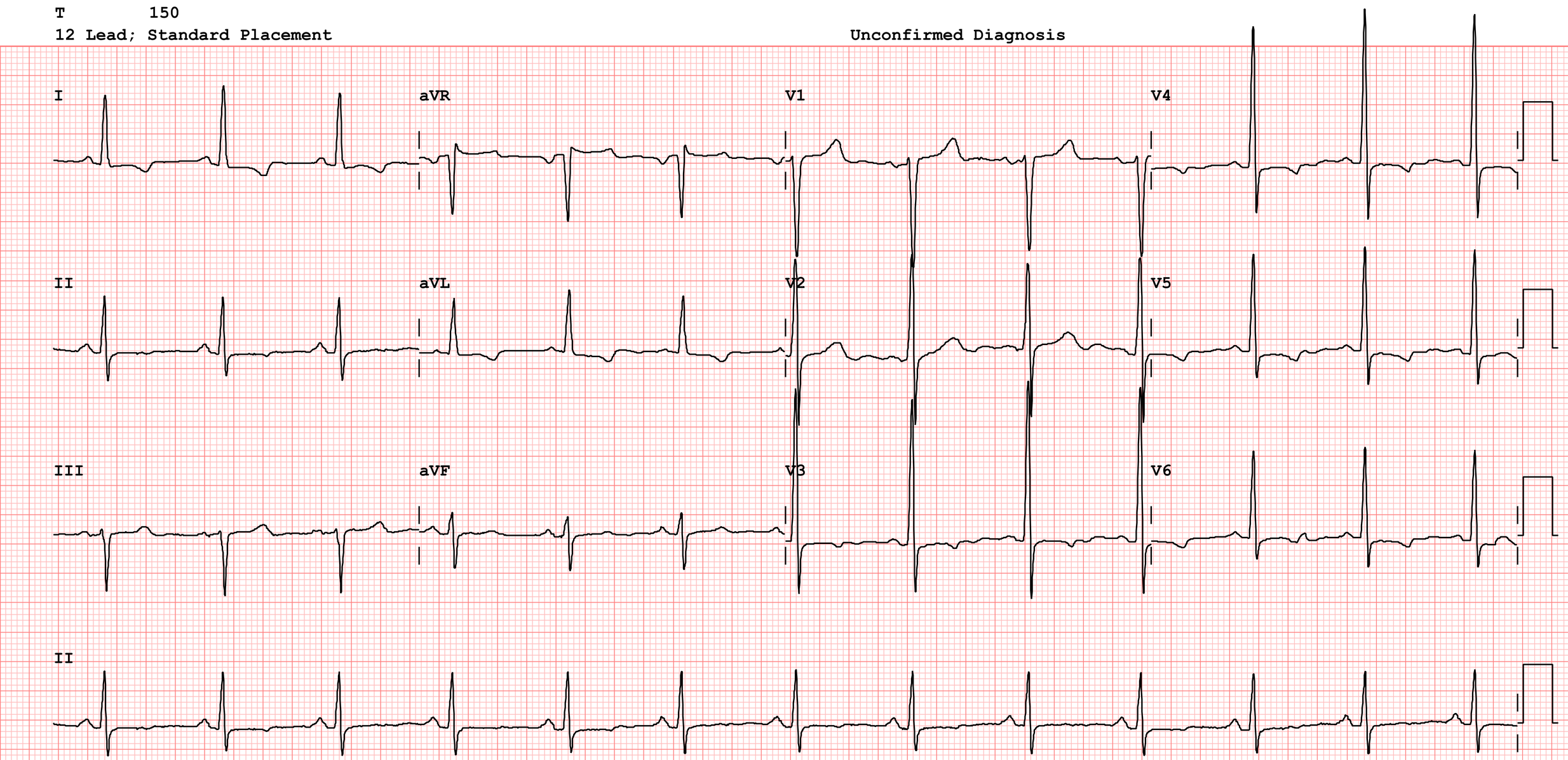
SUNKAR SRIDHER 25/06/2021 18:14:30

42 Years Male SRINIVASA HEART CENTRE,HNK,WGL.

Rate	77	. SINUS RHYTHM	normal P axis, V-rate 50- 99
RR	779	. ABNORMAL R-WAVE PROGRESSION, EARLY TRANSITION	QRS area>0 in V2
PR	157	. ABNORMAL T, CONSIDER ISCHEMIA, LATERAL LEADS	T <-0.20mV, I aVL V5 V6
QRSD	101		
QT	387		
QTcB	438		
QTcF	421		
--AXIS--			
P	44		
QRS	-5		
T	150		

- ABNORMAL ECG -

12 Lead; Standard Placement Unconfirmed Diagnosis



Device: Speed: 25 mm/sec Limb: 10 mm/mV Chest: 10.0 mm/mV F 60~ 0.15-150 Hz 100B CL P?